Squamous cell carcinoma of the left temporal region

Albinas Gervickas, Raimundas Golubevas, Alvydas Gleiznys

SUMMARY

Clinical case is about squamous cell carcinoma in region of face and head. Patient was diagnosed with 6-7 cm tumor in region of temple in the left side of the face. Patient took his first medical advice after 8 years then he felt first symptoms. After full examination of a patient there was decided to eradicate the tumor radically and reconstruct the defect primarily with skin graft. In a three months after the operation good esthetic effect is visible. Patient was send to a local doctor for a regular observation because of possible recurrence. No data of recurrence, during two years of regular observation, was given.

Key words: squamous cell carcinoma, soft tissue neoplasms, skin grafting.

INTRODUCTION

Growth of sickness rate of skin cancer is very high all over the world [2, 3]. Every year in Lithuania there are ~1800 of new skin cancer cases. Women get skin cancer more frequently than men. Compare to other illnesses skin cancer for men is in first position after lungs and prostate cancer, for women skin cancer is in second position after breast cancer [4]. Usually skin tumors are divided to malignant and nonmalignant (benign tumors). Malignant tumors are (skin cancer):

- 1. Basal cell carcinoma (~75%);
- 2. Squamous cell carcinoma SSC (~20%);
- 3. Malignant Melanoma (~5%) [5];

The main factors, what causes skin cancer and malignant tumors is direct affection of the sun, boundless staying in the sun, pigment type of the skin, sex, age, geographical situation (close to equator), chemical cancerous materials [6-13].

Squamous cell carcinoma is a malignant epithelial tumor which originates in epidermis, squamous mucosa or areas of squamous metaplasia. SSC is more aggressive, usually it has invasion in to deeper skin lamella, metastases in to other organs and structures [1]. In the beginning of the illness there

All kind of skin cancers is been diagnosed by carrying out cytological and histological tests, it has to be done as soon as it is possible, because it causes better prognoses.

CLINICAL CASE

Patient: 64 year old white man was referred to

can be seen small, red color, scurfy spots with non-

painful surface. Later, these spots can become in to

bleeding ulcers. This kind of tumors (squamous cell

carcinoma) can be treated in 95 cases of 100, but it

has to diagnosed in the early stage of illness [14].

Patient: 64 year old white man was referred to our service with a history of a progressively growing left temporal painless tumor for the last 8 years. Clinical examination revealed a hard non mobile 6-7cm bleeding tumor in the left temporal region (Fig. 1).

According to the anamnesis, the patient started to complain about his condition eight years ago, he developed a minor skin lesion on the left temporal region which was not cured. Three years later, a tumor started to grow on the same spot. Until first appointment at the outpatient clinic, the tumor grew up to the size of 6-7 cm. The patient was declining any medical help from fear of pain.

Because of this ailment patient was hospitalized in to Department of oral and maxillofacial surgery, University of Health Science, Kaunas clinics. A CT scan study of the head showed an additional derivative of size 6-7 cm in the temporal region of the left side. With these findings, biopsy was performed for histological analysis. Received results of the histological test revealed a squamous cell carcinoma.

Albinas Gervickas* – D.D.S., PhD, assoc. prof. Raimundas Golubevas* – D.D.S., resident student Alvydas Gleiznys* – D.D.S., PhD, assoc. prof.

Address correspondence to Dr. R. Golubevas, Department of oral and maxillofacial surgery, Kaunas Clinic, Eiveniu 2, LT-50028 Kaunas, Lithuania.

E-mail address: raimis.go@gmail.com

^{*}Department of oral and maxillofacial surgery, Kaunas Clinic, Lithuanian University of Health Science, Kaunas, Lithuania

CASE REPORTS A. Gervickas et al.

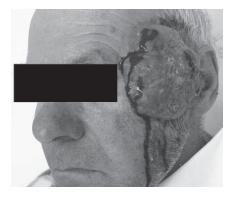

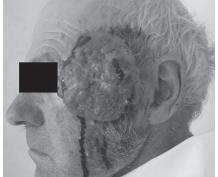

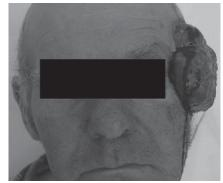

Fig. 1. View before operation

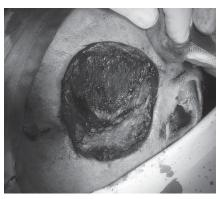

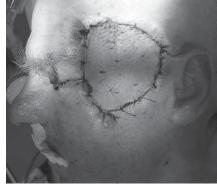

Fig. 2. Removed tumor

Fig. 3. Skin graft

Surgical excision and primary reconstruction were planned for treatment. The patient underwent tumor excision through a radial incision around the tumor. Excision was performed with safety margins of 1 cm healthy tissue (Fig. 2).

After removal a soft tissues defect comprised the skin, fascia and fat tissue. Clinically, temporal muscle was intact (Fig. 3). The planned reconstruction included covering defect with split skin graft (Thiersch graft) [15]. Frontal surface of thigh was selected as donor region. During operation, no significant blood loss was observed.

sion of the tumor is not reaching the resection margins. Tumor was removed radically. The immediate postoperative period was uneventful. After three months the skin graft is been totally healed (in some places still covered by scab), the esthetic appearance of the patient is satisfactory, and there are no signs of tumor recurrence (Fig 4).

In the findings of histological test there was indicated that exten-

DISCUSSION AND CONCLUSIONS

Squamous cell carcinoma diagnosed in its early stage and still not extended, in comparison, can be treated easily [16]. However, if the illness is diagnosed later or the patient will delay to take medical advice, it can result in non-effective treatment and more frequent recurrence. Metastases in lymph nodes causes higher risk of death rate, however if there is aimed a combined surgical and radiation treatment, possibility of lasting alive in next 5 year is can be reached up to 75 cases of 100 [17]. If the metastases

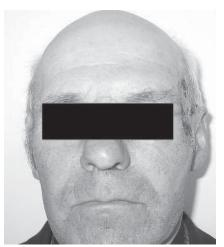

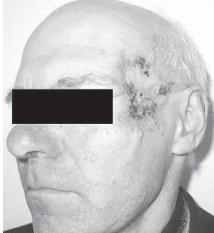

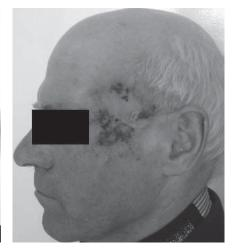

Fig. 4. View before operation

A. Gervickas et al. CASE REPORTS

have extension to the lungs surgical treatment is noneffective. However, after the surgical treatment, in case of non-extended squamous cell carcinoma, there is a possibility of 40% for the appearance of recurrences in next two years. Patients, who is in the list of higher risk of possible appearance of recurrences has to take tests in every 3-6 months in first two years after the diagnose and treatment. During two years of regular observation of our patient, no data of recurrences was given by local doctors.

REFERENCES

- 1. Rigel DS, Friedman RJ, Dzubow LM, et al. Cancer of the skin. Philadelphia: Elsevier Saunders; 2005.
- Ceilley RI, Del Rosso JQ. Current modalities and new advances in the treatment of basal cell carcinoma. Int J Dermatol 2006;45:489-98.
- 3. Devirgiliis V, Panasiti V, Curzio M, Gobbi S, Rossi M, Roberti V, et al. Complete remission of nodular basal cell carcinoma after combined treatment with photodynamic therapy and imiquimod 5% cream. Dermatol Online J 2008;14:2
- Lietuvos vėžio registras. 2010. Available from: URL: www.loc.lt
 Johnson TM, Rowe DE, Nelson BR, Swanson NA. Squamous cell carcinoma of the skin (excluding lip and oral mucosa). J Am Acad Dermatol 1992;26(3 Pt 2):467-84
- 6. Leiter U, Garbe C. Epidemiology of melanoma and non melanoma skin cancer--the role of sunlight. Adv Exp Med Biol 2008; 624:89-103.
- 7. Masini C, Fuchs PG, Gabrielli F, Stark S, Sera F, Ploner M, et al. Evidence for the association of human papilloma virus infection and cutaneous squamous cell carcinoma in immunocompetent individuals. Arch Dermatol 2003;139:890-4.
- Wong SS, Tan KC, Goh CL. Cutaneous manifestations of chronic arsenicism: review of seventeen cases. J Am Acad Dermatol 1998;38(2 Pt 1):179-85
- 9. Herman S, Rogers HD, Ratner D. Immunosuppression and squamous cell carcinoma: a focus on solid organ transplant recipients. Skinmed 2007;6:234-8.

- 10. Mehrany K, Weenig RH, Pittelkow MR, Roenigk RK, Otley CC. High recurrence rates of squamous cell carcinoma after Mohs' surgery in patients with chronic lymphocytic leukemia. Dermatol Surg 2005;31:38-42
- 11. Nguyen P, Vin-Christian K, Ming ME, Berger T. Aggressive squamous cell carcinomas in persons infected with the human immunodeficiency virus. Arch Dermatol 2002;138:758-63.
- 12. Mallipeddi R. Epidermolysis bullosa and cancer. *Clin Exp Dermatol* 2002; 27:616-23.
- 13. IARC Working Group on the Evaluation of Carcinogenic Risks to Humans. Human papilloma viruses. *IARC Monogr Eval Carcinog Risks Hum* 2007; 90:1-636.
- 14. Rowe DE, Carroll RJ, Day CLJr. Prognostic factors for local recurrence, metastasis, and survival rates in squamous cell carcinoma of the skin, ear, and lip. Implications for treatment modality selection. J Am Acad Dermatol Jun 1992;26:976-90.
- 15. Split-skin graft. HighBeam Research. 2010. Available from: *URL*: http://www.encyclopedia.com/doc/1O62-splitskingraft.
- 16. Preston DS, Stern RS: Non melanoma cancers of the skin. N Engl J Med 1992;327:1649-62.
- 17. Veness MJ, Morgan GJ, Palme CE, Gebski V. Surgery and adjuvant radiotherapy in patients with cutaneous head and neck squamous cell carcinoma metastatic to lymph nodes: combined treatment should be considered best practice. *Laryngoscope* 2005;115:870-5.

Received: 21 02 2011 Accepted for publishing: 22 12 2011